## Letter to the Editor: New Observation



## Typical Absence Status Epilepticus in Later Life Precipitated by Spirometry

José L. Fernández-Torre<sup>1,2,3</sup> <sup>(h)</sup>, Alicia Paramio-Paz<sup>1,3</sup>, Sandra Campos-Fernández<sup>4</sup>, María Rivera-Sánchez<sup>5</sup>,

Pedro Orizaola<sup>1</sup> and Miguel A. Hernández-Hernández<sup>3,4</sup>

<sup>1</sup>Department of Clinical Neurophysiology, Marqués de Valdecilla University Hospital, Santander, Cantabria, Spain, <sup>2</sup>Department of Physiology and Pharmacology, School of Medicine, University of Cantabria, Santander, Cantabria, Spain, <sup>3</sup>Biomedical Research Institute (IDIVAL), Santander, Cantabria, Spain, <sup>4</sup>Department of Intensive Medicine, Marqués de Valdecilla University Hospital, Santander, Cantabria, Spain and <sup>5</sup>Department of Neurology, Marqués de Valdecilla University Hospital, Santander, Cantabria, Spain

**Keywords:** Absence status epilepticus; Typical absence status epilepticus; Older people; Generalized nonconvulsive status epilepticus; Videoelectroencephalography

Typical absence status epilepticus (ASE) is a rare cause of confusion in the elderly population requiring urgent videoelectroencephalogram (VEEG) evaluation.<sup>1</sup> The diagnosis and classification may be a challenge. It most frequently represents reactivation of a previous genetic generalized epilepsy (GGE), although it may also represent a form of presentation in elderly people with epilepsy that begins in childhood or adolescence and that has not been diagnosed or treated.<sup>1</sup> Most rarely, it may be the presentation *de novo* of late-onset GGE.<sup>1–3</sup>

A 65-year-old man with chronic pulmonary obstructive disease undergoing evaluation for lung transplantation came to our hospital for pulmonary function tests. During the spirometry, the patient had a sudden episode of loss of consciousness with a fall to the ground and tonic contraction of the body and the four extremities without myoclonic jerks or other abnormal movements. The code for intrahospital cardiac arrest was activated. The intensivist in charge found a sinus tachycardia at 135 bpm. Subsequently, the patient regained consciousness but remained severely agitated and confused and was immediately transferred to the intensive care unit. An urgent VEEG showed recurrent rhythmic generalized polyspike-and-wave complexes (PSWC) and spike-and-wave complexes (SWC) at 3-4 Hz with preserved alpha activity over the posterior regions compatible with the diagnosis of typical ASE (Figure 1). Slowing of the background was not seen. During the recording, 5 mg of intravenous midazolam were administrated with normalization of mental status in the following hours. In addition, treatment with levetiracetam (1000 mg/12 h) was started. Computed tomography scan of the brain was normal. When the case was discussed in the EEG meeting, the need to perform serial EEGs was suggested to determine the patient's diagnosis of likely undiagnosed epilepsy. A second VEEG revealed generalized paroxysms of SWC at 3-4 Hz and a generalized photoparoxysmal response (generalized spike-wave activity limited to the stimulus train) at 30 Hz. Given the normal baseline cognition, photosensitivity, an EEG with normal background activity and

typical paroxysms of PSWC and SWC on VEEG with an episode of typical ASE, we proposed the diagnosis of GGE. The patient confirmed having had "thought blocks" and attention deficit at the age of 9 years, but a diagnosis of epilepsy had never been made.

This case represents a clear example of typical ASE in the course of an undiagnosed benign GGE and helps to further delineate the spectrum of clinical presentation of typical ASE in older people. Although our patient had no prior diagnosis of GGE, a detailed clinical history and subsequent VEEG confirmed the existence of a benign form of GGE complicated by an episode of typical ASE. Recently, a single-center retrospective cohort study has provided a detailed electroclinical profile of patients with *de novo* extreme late-onset GGE in older adults and the elderly.<sup>4</sup> The authors also did a systematic review of the literature and found that late-onset GGE is rare and usually has a good prognosis. Of note, five patients (one in this cohort and four in the literature) had an initial presentation of typical ASE.<sup>1,4</sup>

Most frequently, in older people, the occurrence of typical ASE represents an aggravation or reactivation of a known pre-existing GGE.<sup>1</sup> Often, these patients have been seizure-free for years and may suffer from episodes of altered mental status secondary to typical ASE when they reach an older age. Later life could represent a period of vulnerability associated with predisposing factors including chronic ischemia, white matter disease, cerebral atrophy, metabolic derangements, hormonal changes, and polypharmacy in patients with GGE. In a previous study, four of six patients had small vessel brain disease and/or cortical–subcortical atrophy on neuroimaging studies.<sup>1</sup> Indeed, some authors have suggested that the increase in cerebrovascular lesion burden can alter cortical excitability and lower seizure threshold in patients with a genetic predisposition.<sup>3</sup>

In the case of an elderly patient with no history of epilepsy who has new onset of an ASE episode, the first option would be to consider *de novo* ASE of late onset (dnASLO).<sup>5</sup> This entity is considered a provoked or situation-related type of generalized

Corresponding author: Prof. José L. Fernández-Torre, Department of Clinical Neurophysiology, Marqués de Valdecilla University Hospital, Avda. Valdecilla, s/n. 39008 Santander, Cantabria, Spain. Email: joseluis.fernandezt@scsalud.es; ftorrenfc@hotmail.com.

Cite this article: Fernández-Torre JL, Paramio-Paz A, Campos-Fernández S, Rivera-Sánchez M, Orizaola P, and Hernández-Hernández MA. (2024) Typical Absence Status Epilepticus in Later Life Precipitated by Spirometry. *The Canadian Journal of Neurological Sciences* 51: 333–335, https://doi.org/10.1017/cjn.2023.9

<sup>©</sup> The Author(s), 2023. Published by Cambridge University Press on behalf of Canadian Neurological Sciences Federation.

malinnahan	munputanin	man M. m		my with the	my	mann	Manna	mm
manne	munity	man My Man		Man	mound	www.	mmmm	mm
monum	manum	min war in	mont	mound	monun	1 mm	monthon	mm
monument	monor	month	mann	mont	manna	moun	manna	mm
mylimmonth	month MM Manun	monorth m		mar w Mr M	my runne	Multimption	m Multim	m
-Windrawha	mar My women	manmar Mr Shop		- March March	minin	my with more	and the second	mm
monum	montheman	min marine	mont	mound	Junio	manne	man	mm
manner		mana mana mana mana mana mana mana mana	and the second s	mana	monum	a manufacture of the second se	munder	m
				ب باب باب				
mannah	-unp Mann	man M			nnumm	WWW	Why may	M
monum	www.www	My My me		man www.w	Luthun	www.		m
manun	- where the second s	- Mary Mary	~~~~~~~~~~~~~~~~~~~~~~~~~~~~~~~~~~~~~~~	month	Junio	Man	- Markan Markan	m
monter	manth	mana and the second	Maria	- mar mar M	Mummun	Mummu	mun MM-m	mm
							1 I I I I I I I I I I I I I I I I I I I	
-my many	- Martin Martin			The second second	hand	Mymp	man the former	m
-Month and	man M. M. Marian	manner Mr 2000mm	and when we we want		Jun hannesses	and in the way	many M. M. W. W.	mu
man man	man Martin war	menninger and	and	mound in	1 marine	- manun manun	munum	Hum
my www. www.		- marken w	www.		manna .	Manne Marine	men war	mm
		manum When the		mp of W M	Carl Marrie 1	M. M. W. Marine		W.~~~
- Manuta and		man water	~~~~~~~~~~~~~~~~~~~~~~~~~~~~~~~~~~~~~~~	men M M	mannam	a manun	munder March	1 - F
			1 1 1	1 1			1 1 1 1	1 seg
K.L.M. Marth	1 Marthalt	- 1 - 1 - 1 - 1 - 1 - 1 - 1 - 1 - 1 - 1	~					Land
whitsh este des	m. the second	40					- A A A	
man	man har been	MM	when	man man	and many	What when a	monum	m
and which	mun Munn	- Martin Martin	martin	The way	America	and the main of the second of	munum v	1 mon
much my man	men minun	mun and mar	La Martin	man Mon	ma hanna	and the second	anna washin	man
marine marine	my William	- martine war	monum	wwww	man man was well as the second se	and when the second sec	man 1	
untrale and a	marcale le .					1. me m	Mr. May	
	and when the		MW MM	THE MAN	al manual a	What arment	The way the	
	man with man in		and a sure of the second se	the way way	Jammin h	ensis mornes.	Lanna marchert.	myn
manus al mar	manum	an survey when	- www.	man mor	, Jume	around war	month a	m
			- martine menter	manulan		month	man Alasan	hund
much Mr. Mr	muchman	a here and here				I M	M. A. BALL	
10 mm	- here here	and the second second	Mar	man man		manna.	- Margaran	
when the work	man Winner	- man white	and a second	The way	Warner A	and the second	and the second	man a
and the second	man w minin	and the second second		The second se	A months	and the second	min Mary	min
and the second second	mun . M. mun	mun when		and which a	munine to	and hours	mon when here	
mynde	marken H .			man	المعبر المرا	manna m	man and a state of the	1 m
man Month and the	un provide the warm	- man Winter		when and		Manstructure	Mumm Biten	
warman and and and		man man man	an annun	man	and	when the manual of the second s	L'IN ANY	month
margaret and	month	and a second and a second and	X	aller a	a la maria	has minered	CTTMWQ Y	hann
and the second	and the second		A month	and a starter	mul mana	and the second		
mmy Martin	and the second	monthing		min.		man	mummer	
marina	man Anna			in many	Manager	man man	005 M M M	uV.
a my and my	Contrada. An and a second	The second		a w. whow	w handling a	www.	mend man and an	
	Indra have					Indan -	Intal.	1 seg
			FF		4 4	r r r		
				human	******	awa manana manana		
mon and the second second	mun M Munner	a har and a second s	man W. W. M.	harmon	maran and and a second		**********************************	aman
		mon manus	month for	Virismum	*****		****	
	man		and the presserve	1 marine				*****
	1.40							
	and the second s	warmen warmen warmen	mander WAN MA MA	An and an and a second	and the second second			
www.www.www.	mandallana	mummerun	man WWW	Mymmum	ana manageran		Martin	mann
Markadore and a second a second a	men Manual	man manufactures	Mar Marine	Minim	when we have a set of the set of		mannessen and a second	an men warme
man man	min Winner	mere and the second	and the second of the	Mar man	an marked a grade and		and the second	
	at the star							
		Martin and a state of the state		howww				
	and the former		MAN W	min				
	and a warmen		man work the					
	man M Marine	and the second s	mmannin	mount			*****	
			. Andre	A.				
				Mumme		en and the second second		
	man and a second	monterestation	mun v W W	Momme		an management	and the second s	- marine
	mun Munu			7 14 44 44 44 44	munnommen	the second and a second	man when man	monen
			man w W	romman				
		man man man man	and and all all all all all all all all all al	any me				•••••
	mandrimm		and and all all all all all all all all all al	any me				·····
	mandrimm		and and all all all all all all all all all al	any me				
				any me			2	200 uV

Figure 1: A) and B) First VEEG revealing continuous recurrent generalized paroxysms of polyspikes and spike-wave complexes at 3–4 Hz with preserved alpha activity over posterior regions in keeping with the diagnosis of typical absence status epilepticus. Low filter: 0.53 Hz; High filter: 70 Hz; Notch filter: 50 Hz. Speed: 30 mm/second. C) Second VEEG study showing brief generalized paroxysms of spike-wave complexes supporting the diagnosis of generalised genetic epilepsy. Low filter: 0.53 Hz; High filter: 70 Hz; Notch filter: 50 Hz. Speed: 30 mm/second.

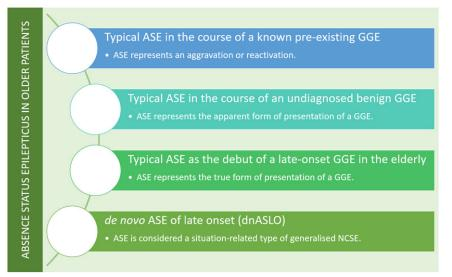

**Figure 2:** Types of ASE in mentally normal older people. ASE: absence status epilepticus; GGE: generalized genetic epilepsy; NCSE: non-convulsive status epilepticus.

non-convulsive status epilepticus. In these cases, clinical history should focus on possible exogenous triggers such as psychotropic medications, antidepressants, antiepileptic drugs, antibiotics, and antineoplastic agents, alcohol, and metabolic disturbances.<sup>1</sup> However, in our patient, the presence in the first VEEG of well-formed generalized symmetrical and synchronous PSWC and SWC, led us to suspect the existence of an underlying GGE. Typical ASE may be the presentation of late-onset GGE in the elderly<sup>2,3</sup> (Figure 2). In these patients, the episode can be categorized as true *de novo* typical ASE of late onset (*de novo* late-onset typical ASE). Although some authors use the term "*de novo*" only in subjects with dnASLO, when epilepsy starts in old age with an episode of typical ASE, the epilepsy is "new" and hence "*de novo*". To add "typical" would suggest that the patient has GGE. The terminology "idiopathic late-onset ASE" has also been used.<sup>2</sup>

The patient was seizure-free until old age. Although we cannot rule out the existence of subclinical seizures that had gone unnoticed for years, this seems unlikely. Unexpectedly, the spirometry was associated with a typical episode of ASE. We hypothesize that the respiratory effort during spirometry would have played a role similar to that of hyperventilation in triggering the ASE episode. Hyperventilation causes cerebral vasoconstriction secondary to hypocapnia and respiratory alkalosis, leading to a state of thalamo-cortical excitability. It is well-known that this activation procedure is considerably more effective in generalized epilepsy. Our patient had a sinus tachycardia. In a past prospective multicenter study, although hyperventilation was rarely associated with adverse events, one of the patients experienced symptomatic tachycardia.<sup>6</sup>

We emphasize that ASE occurring for the first time in elderly people is not necessarily secondary to external provoking factors but may rarely be the late presentation of an unknown or undiagnosed GGE in the elderly.

In summary, typical ASE may be the beginning and initial presentation of GGE in the elderly.<sup>1</sup> A high level of suspicion and consecutive VEEGs are needed to confirm the diagnosis.

- Disclosures. Dr Fernández-Torre reports no disclosures.
  - Dr Paramio-Paz reports no disclosures.
  - Dr Sandra Campos-Fernández reports no disclosures.
  - Dr Pedro Orizaola reports no disclosures.
  - Dr María Rivera-Sánchez reports no disclosures.
  - Dr Hernández-Hernández reports no disclosures.

**Statement of Authorship.** JL Fernández-Torre was a lead author and wrote the paper and performed the literature review with substantive contributions of expertise and editing by MA Hernández-Hernández, Pedro Orizaola, and A Paramio-Paz. JL Fernández-Torre, A Paramio-Paz, Sandra Campos Fernández, and María Rivera-Sánchez identified the case in clinical grounds. JL Fernández-Torre obtained and edited the figures. All authors finalized the last version.

**Ethical Position Statement.** We confirm that we have read the Journal's position on issues involved in ethical publication and affirm that this report is consistent with those guidelines.

## References

- Fernández-Torre JL, Hernández-Hernández MA, Orizaola P, Paramio-Paz A, Vázquez-Higuera JL, Marco de Lucas E. Typical absence status epilepticus in older people: syndromic delineation. Epileptic Disord. 2022;24:1–6. DOI: 10.1684/epd.2022.1422.
- Pro S, Vicenzini E, Randi F, Pulitano P, Mecarelli O. Idiopathic late-onset absence status epilepticus: a case report with an electroclinical 14 years follow-up. Seizure. 2011;20:655–8. DOI: 10.1016/j.seizure.2011.03.009.
- 3. Brigo F, Tavernelli V, Nardone R, Trinka E. De novo late-onset absence status epilepticus or late-onset idiopathic generalized epilepsy? A case report and systematic review of the literature. Epileptic Disord. 2018;20:123–31. DOI: 10.1684/epd.2018.0961.
- Alzahrany M, Punia V. Extreme late onset of genetic generalized epilepsy in older adults and the elderly: a cohort study and literature review. Epilepsia Open. 2022, DOI: 10.1002/epi4.12671.
- 5. Thomas P, Beaumanoir A, Genton P, Dolisi C, Chatel M. De novo absence status of late onset: report of 11 cases. Neurology. 1992;42:104–10.
- Kane N, Grocott L, Kandler R, Lawrence S, Pang C. Hyperventilation during electroencephalography: safety and efficacy. Seizure. 2014;23:129–34. DOI: 10.1016/j.seizure.2013.10.010.