Laryngology & Otology

cambridge.org/jlo

Clinical Record

Dr H Walters takes responsibility for the integrity of the content of the paper

Cite this article: Walters H, Lee-Warder L, Mentias Y, Arullendran P. Cartilage grafts mimicking cholesteatoma recurrence on diffusion-weighted magnetic resonance imaging: a case series. *J Laryngol Otol* 2023; **137**:938–941. https://doi.org/10.1017/ S0022215123000117

Accepted: 10 January 2023 First published online: 8 February 2023

Key words:

Cholesteatoma; Diffusion Magnetic Resonance Imaging; Ear; Middle/Pathology; Ear; Middle/Diagnostic Imaging

Author for correspondence:

Dr H Walters, ENT Department, Sunderland Royal Hospital, Kayll Road, Sunderland SR4 7TP, UK E-mail: holt.walters@nhs.net

Cartilage grafts mimicking cholesteatoma recurrence on diffusion-weighted magnetic resonance imaging: a case series

H Walters 💿, L Lee-Warder, Y Mentias and P Arullendran

ENT Department, Sunderland Royal Hospital, Sunderland, UK

Abstract

Background. Cholesteatomas present a high risk for residual and recurrent disease, and the surveillance of post-operative patients can be challenging. Diffusion-weighted magnetic resonance imaging is becoming the preferred method for investigating recidivism; however, false positive imaging findings increase the risk of patients undergoing unnecessary second look surgery.

Case reports. This study reports two patients with false positive diffusion restriction associated with cartilage grafts that mimicked cholesteatoma and resulted in second look surgery with no disease found at operation. This study also discusses the related medical literature, including potential causes of abnormal diffusion restriction and methods to negate this.

Conclusion. Caution should be exercised when considering second look surgery in the presence of a cartilage graft and a high confidence of disease clearance. A multi-disciplinary approach is recommended for the operating surgeon to review the images with a radiologist.

Introduction

Detecting recidivous cholesteatoma following surgical treatment continues to be a challenge of otological practice. Published literature suggests that cholesteatoma recidivism occurs in 5-17 per cent of canal wall down and 9-70 per cent of canal wall up procedures.¹

The methods of surveillance for cholesteatoma have evolved, with diffusion-weighted magnetic resonance imaging (MRI) becoming the modality of choice over second look surgery. Diffusion-weighted MRI has been demonstrated to be reliable for detecting cholesteatomas as small as 2–3 mm.^{2,3} A systematic review by Jindal *et al.* showed that non-echoplanar imaging MRI 'has a sensitivity, specificity, and positive and negative predictive value of 91 per cent, 96 per cent, 97 per cent, and 85 per cent, respectively'.⁴

Non-echoplanar diffusion-weighted imaging is preferred to other MRI sequences because it is advantageous in distinguishing cholesteatoma from inflammation by providing thinner cuts, higher resolution and less artefact. This translates into a reduced risk of undertaking unnecessary second look procedures.^{3,4,5}

When compared with second look surgery, diffusion-weighted MRI is favoured because it is lower in risk and cost, especially when there is no evidence of cholesteatoma in around 52-67 per cent of cases.⁵

False positive diffusion-weighted imaging findings can result in unnecessary revision surgery, which places patients in danger of unnecessary complications and produces additional healthcare costs.⁵ False positive diffusion-weighted imaging findings are poorly described in the literature with reference to cholesteatoma surveillance.^{3,5}

We describe the cases of two patients with cartilage grafts producing false positive findings mimicking cholesteatoma with genuine diffusion restriction on diffusion-weighted MRI who had no evidence of disease at second look surgery.

Case reports

Patient 1

The first patient was a 59-year-old female who underwent a routine diffusion-weighted MRI to exclude residual disease two years after clearance of a left-sided cholesteatoma prior to discharge from further follow up. At the time of scanning, she was asymptomatic and clinical examination was normal, with no evidence suggestive of residual disease. She had undergone a left attico-antrostomy in 2017 to remove a left attic cholesteatoma that extended into the mastoid antrum. The attic defect had been closed with a tragal cartilage graft.

The diffusion-weighted MRI showed a 2-mm area of restricted diffusion in the left epitympanum (Figure 1), which corresponded to a low area on the apparent diffusion co-efficient map.

© The Author(s), 2023. Published by Cambridge University Press on behalf of J.L.O. (1984) LIMITED

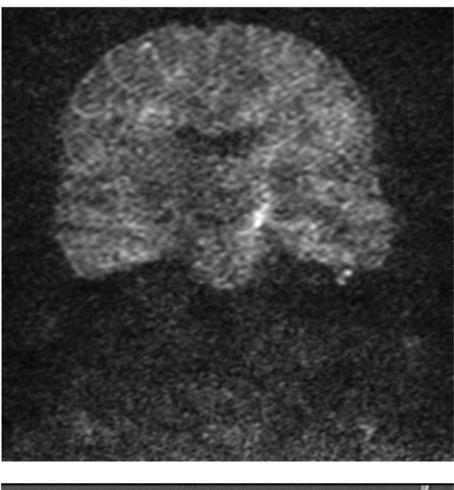

Figure 1. Coronal plane magnetic resonance imaging (non-echoplanar diffusion-weighted imaging) showing an area of restricted diffusion in the left epitympanum.

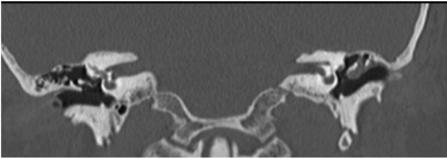

Figure 2. Axial plane computed tomography of temporal bones showing a left-sided intermediate density opacity in Prussak's space.

On further clinical examination, no attic defect or keratin was detected. However, there was evidence of fullness in the left attic, and therefore a high-resolution non-contrast computed tomography (CT) scan of the temporal bones was requested to further evaluate the area. The CT scan (Figure 2) demonstrated a small focal opacity in Prussak's space, consistent with the MRI findings.

Second look tympanoplasty was undertaken with superior tympanomeatal and conchomeatal flaps elevated for access. The attic was visualised well and was also inspected with a 30° otoendoscope. Cartilage filler was present at the site corresponding to the diffusion restriction on the MRI, with no evidence of recidivous cholesteatoma.

Patient 2

The second patient was a 53-year-old female who had undergone a left mastoidectomy in 1977, followed by a right atticotomy with cartilage graft in 2017 to reduce the size of the cavity.

She had presented to the ENT department acutely in 2020 with right-sided post-auricular pain; there was no discharge,

hearing loss, vertigo or tinnitus. On examination, the right attic was retracted, and although the full depth of the retraction was not fully visualised, there was no evidence of keratin or discharge. There were no concerns regarding the left ear.

A high-resolution CT scan of the temporal bones was performed (Figure 3a), demonstrating non-specific opacification within the right aditus ad antrum and the mastoid antrum. Non-echoplanar diffusion-weighted MRI demonstrated an area of diffusion restriction (Figure 3b) consistent with the area of opacification on the CT scan.

Right revision atticotomy was undertaken; however, at operation, no cholesteatoma was encountered, and the area of diffusion restriction corresponded to the cartilage graft that had been used in the original procedure to reduce the size of the mastoid cavity.

Discussion

There are a number of published cases of false positive non-echoplanar imaging findings that include malignancy (external auditory canal squamous cell carcinoma), structures

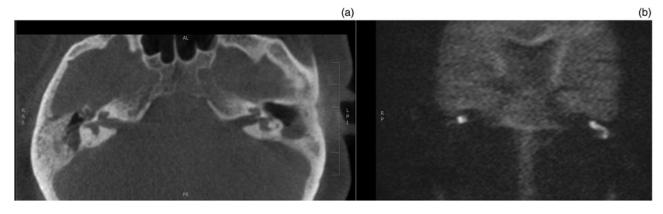

Figure 3. (a) Axial plane computed tomography of temporal bones showing evidence of bilateral mastoidectomies with non-specific opacities in the surgical cavities. (b) Coronal plane magnetic resonance imaging (non-echoplanar diffusion-weighted imaging) showing evidence of bilateral diffusion restriction.

containing fluid (e.g. abscess cavity, cyst or cholesterol granuloma, or encephalocele), iatrogenic causes (e.g. cartilage or bone grafts; bone dust, pâté or powder; silastic sheet and dental brace artefact) and incidental findings (e.g. non-specific inflammation, cerumen and tympanosclerosis).^{3,5}

Lingam *et al.* described methods to negate pitfalls in specificity, such as multi-disciplinary discussion of questionable high diffusion-weighted imaging signals between otologists and radiologists in order to corroborate information such as the operative approach, location and type of materials used, confidence of successful clearance, extent of disease, current clinical status of the ear, and examination findings, which are useful factors for determining the risk of recidivism. They also suggested that additional imaging, such as further MRI sequences, apparent diffusion co-efficient values and fusion with high-resolution CT images, is a good adjunct to diffusion-weighted imaging and apparent diffusion co-efficient mapping to interrogate potentially spurious results.³

Diffusion-weighted imaging relies upon the measurement of Brownian motion of water molecules because diffusion restriction occurs as a result of limited motion of water molecules within tissues. Cellular tissue contains fluid, giving it a lower diffusion co-efficient in comparison with non-cellular structures and therefore producing high signal intensity in material such as keratin.⁵ Apparent diffusion co-efficient mapping quantifies the diffusion of water molecules in tissue and can be used to cross-examine areas of diffusion restriction, distinguishing between true restriction and T2-weighted shine-through.⁵

Interestingly, in the case of patient 1, despite multiple modalities of imaging, the cartilage filler was not identifiable as a false positive finding. The area of diffusion restriction from the cartilage filler corresponded to the same point on the apparent diffusion co-efficient map and was consistent with the high-resolution CT temporal bone imaging. Patient 2 had also undergone high-resolution CT of the temporal bone in addition to non-echoplanar imaging MRI, and again, even with additional imaging techniques, the false positive finding was not discernible through imaging alone. We ask whether re-look surgery could be avoided with repeat scanning in patients who have diffusion restriction in the presence of features that favour a false positive finding over recidivous cholesteatoma.

The timing of post-operative surveillance scanning remains a point of debate in terms of both length of follow up and frequency of imaging. Steens *et al.* found that 14 of 45 (31 per cent) of post-operative patients with a normal clinical assessment and no disease on their first follow-up diffusionweighted imaging had positive or equivocal findings on repeat scanning 6 months later, and 5 of 45 (11 per cent) had cholesteatoma confirmed during re-look surgery.⁶

Muhonen *et al.* discussed the only other four reported cases of false positive non-echoplanar diffusion-weighted imaging results associated with cartilage grafts. The authors were confident in all cases that complete cholesteatoma clearance was achieved during the initial surgical procedures. One patient underwent revision surgery with no evidence of disease encountered. The other three patients were assessed with clinical examination and repeat imaging with stable or resolved scan findings and no cholesteatoma recurrence on follow up at 52–84 months. On the basis of their experiences, they recommended further non-echoplanar diffusion-weighted imaging to be undertaken at 6 to 12 months where scan findings are suspicious for a false positive.⁵

- Diffusion weighted magnetic resonance imaging (MRI) is a trusted method for assessing post-operative cholesteatomas, but it is not infallible
- Cartilage grafts can produce diffusion restriction on diffusion-weighted imaging sequences, mimicking cholesteatoma
- False positive diffusion-weighted imaging findings should be considered in cases where cholesteatoma clearance is strongly assured
- Clear documentation of the location of cartilage grafts can aid in identifying a false positive MRI finding of cholesteatoma
- When considering false positive diffusion restriction in the context of cholesteatoma, a high index of suspicion for recurrence should be maintained along with a low threshold for second look surgery

Features that may raise concern for false positive diffusion restriction are reduced size and intensity of the lesion on repeat imaging and presence of diffusion restriction away from the initial cholesteatoma location. Conversely, non-resolving lesions, those that increase in size or intensity, and development of symptoms or clinical signs suggestive of recidivism are features that warrant consideration of a further procedure.⁵

We acknowledge that it is difficult to provide definitive advice because there is limited evidence in the medical literature to support the validity of our recommendations; however, we suggest careful documentation of the cholesteatoma location and confidence of clearance in the operation notes. The location of any bone, cartilage or silastic used for grafting should also be noted clearly. In cases where clinical suspicion of recidivism is low, findings of diffusion restriction should be discussed in detail between the otologist and the radiologist. If the clinical and radiological features favour a false positive finding, further surveillance scanning with non-echoplanar diffusion-weighted imaging at 6–12 months may be appropriate because both Muhonen *et al.* and Steens *et al.* have published cases demonstrating resolution of abnormal diffusion restriction in subsequent re-imaging.^{5,6} The caveat to this recommendation is to ensure that close clinical follow up is observed, maintaining a high suspicion for cholesteatoma recurrence and a low threshold for consideration of second look surgery. We advise that the presence of adverse features, such as clinical signs of cholesteatoma, presence of diffusion restriction at the location of the original site and evidence of progression on serial imaging are indications for revision surgery.

Conclusion

The presence of cartilage grafts can produce false positive non-echoplanar diffusion-weighted imaging findings. This is poorly documented in the literature and must be considered where there is high confidence of complete cholesteatoma clearance, presence of diffusion restriction away from the location of the original disease, and diminishing intensity or dimensions on repeat imaging.

Where a false positive is considered, we recommend close clinical follow up and repeat imaging at 6-12 months, with

a low threshold for consideration of revision surgery where new symptoms or clinical signs suggestive of recidivism develop.

Competing interests. None declared

References

- 1 Tomlin J, Chang D, McCutcheon B, Harris J. Surgical technique and recurrence in cholesteatoma: a meta-analysis. *Audiol Neurootol* 2013;18:135–42
- 2 Corrales CE, Blevins NH. Imaging for evaluation of cholesteatoma: current concepts and future directions. *Curr Opin Otolaryngol Head Neck Surg* 2013;21:461–7
- 3 Lingam RK, Nash R, Majithia A, Kalan A, Singh A. Non-echoplanar diffusion weighted imaging in the detection of post-operative middle ear cholesteatoma: navigating beyond the pitfalls to find the pearl. *Insights Imag* 2016;7:669–78
- 4 Jindal M, Riskalla A, Jiang D, Connor S, O'Connor AF. A systematic review of diffusion-weighted magnetic resonance imaging in the assessment of postoperative cholesteatoma. *Otol Neurotol* 2011;**32**:1243–9
- 5 Muhonen EG, Mahboubi H, Moshtaghi O, Sahyouni R, Ghavami Y, Maducdoc M et al. False-positive cholesteatomas on non-echoplanar diffusion-weighted magnetic resonance imaging. Otol Neurotol 2020;41:588–92
- 6 Steens S, Venderink W, Kunst D, Meijer A, Mylanus E. Repeated postoperative follow-up diffusion-weighted magnetic resonance imaging to detect residual or recurrent cholesteatoma. *Otol Neurotol* 2016;**37**:356–61