cambridge.org/cty

Brief Report

Cite this article: Shinozaki RM, Johnson MC, and Gazit AZ (2024) Native aortic root thrombus leading to myocardial infarction in a single ventricle patient. *Cardiology in the Young* **34**: 1397–1400. doi: 10.1017/S1047951124025150

Received: 20 September 2023 Revised: 2 February 2024 Accepted: 24 April 2024 First published online: 16 May 2024

Keywords:

Thrombus; hypoplastic left heart syndrome; systemic thrombolytics

Corresponding author:

R. M. Shinozaki; Email: rshinozaki@llu.edu

© The Author(s), 2024. Published by Cambridge University Press.



Native aortic root thrombus leading to myocardial infarction in a single ventricle patient

Rod M. Shinozaki¹ , Mark C. Johnson² and Avihu Z. Gazit³

¹Department of Pediatrics Critical Care Medicine, Loma Linda University Children's Hospital, Loma Linda, CA, USA; ²Division of Pediatric Cardiology, Department of Pediatrics, Washington University School of Medicine, St. Louis. MI, USA and ³Department of Pediatrics, Divisions of Critical Care Medicine and Cardiology, Washington University School of Medicine, St. Louis. MI, USA

Abstract

We report a 14-month-old male with hypoplastic left heart syndrome, mitral stenosis, and aortic stenosis with native aortic root thrombus. He developed a wide complex ventricular tachycardia and ST-segment elevation myocardial infarction with troponin I levels peaking at 388 ng/mL. He was treated safely with systemic alteplase with a resolution of his regional wall motion abnormality 18 hours later.

In neonates with hypoplastic left heart syndrome (HLHS), incorporation of the hypoplastic native aortic root into the reconstructed neo-aorta as part of the Norwood stage 1 palliation is essential to maintain coronary blood flow in a retrograde fashion. In these patients, native aortic root thrombus (NART) is a rare event with an incidence of 1.2% and may lead to the development of ventricular arrhythmias, electrocardiographic (ECG) signs of ischaemia, and sudden cardiac death.^{1,2} In patients with single ventricle physiology following Norwood operation who present with NART and develop acute decompensated heart failure, prompt treatment is crucial to prevent irreversible myocardial injury and includes surgical thrombectomy, catheter-directed thrombolysis, and systemic thrombolysis. Each one of these approaches carries significant risks. We describe the successful treatment of a 14-month-old with NART who suffered an acute myocardial infarction, with systemic thrombolysis leading to normalisation of systemic oxygen delivery and resolution of ECG and echocardiographic abnormalities.

Case report

A 14-month-old with HLHS mitral stenosis-aortic stenosis, status post-Norwood operation, and bidirectional Glenn palliation was diagnosed by transthoracic echocardiogram during a routine clinic visit with NART measuring 10 mm × 5.7 mm (Fig. 1, Online Supplementary Video 1). This echocardiographic finding was confirmed with a chest CT angiogram (Fig. 2). He previously had a hypercoagulability workup for inferior caval vein and carotid thrombus without abnormalities. He was admitted for therapeutic heparin bridge to warfarin. On hospital day 6, the patient developed acute distress, hypotension, and ST-segment depression (Figure 3a), followed by an acute wide complex polymorphic ventricular tachycardia (Figure 3b). Following initial resuscitation with oxygen supplementation and pain management, the rhythm gradually changed to an organised narrow QRS complex tachycardia (Figure 3c) with a 12-lead ECG consistent with ST-segment elevation myocardial infarction (STEMI) (Fig. 4).

A STAT echocardiogram post decompensation no longer demonstrated the NART but showed new anterior and inferior wall motion abnormalities. Intracranial haemorrhage and stroke were ruled out with head CT and clinical exam. To avoid irreversible myocardial injury, prompt discussions with our cardiothoracic surgeon, cardiac intensivist, and interventional cardiologist concluded that there was a low likelihood of successful catheter-based or surgical recanalisation in this infant, and we elected to treat the patient with systemic tissue plasminogen activator (TPA). As per our institutional guidelines, a baseline coagulation profile and D-Dimer level were established prior to initiation of TPA with the plan to maintain normal levels of platelets, PT and INR, PTT, and fibrinogen, and monitor the expected increase in D-Dimer level. Patient blood type and screen were obtained, and packed red blood cells were ordered to be on standby in case of acute haemorrhage. In the ICU, TPA infusion was initiated, after discontinuation of heparin, and maintained at 0.5 mg/kg per hour for 6 hours. Four hours into the infusion, a coagulation profile was obtained and revealed no significant abnormalities. D-Dimer level increased from baseline of 893–4542 ng/mL (reference range \leq 749 ng/mL). At the conclusion of the infusion, no complications were noted. Heparin infusion was resumed following that.



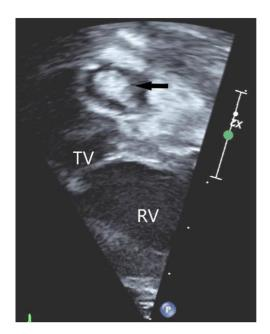

Figure 1. Subcostal coronal view of the native aortic root thrombus designated by the black arrow.

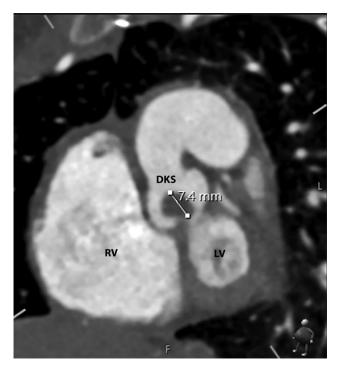

Figure 2. Computed tomographic angiographic paracoronal view demonstrates a large thrombus in the native aortic root adjacent to the aortic valve designated by the measurement bar. DKS, Damus-Kaye-Stansel; LV, left ventricle; RV, right ventricle.

Two hours after discontinuing the TPA infusion, the patient's regional wall motion abnormalities were resolved. His troponin I level peaked at 388.4 ng/mL (normal range 0–0.03 ng/mL) within the first 18 hours and then decreased (Fig. 5) until the day of discharge, 10 days following his acute decompensation. Prior to discharge, haematology was consulted, and the patient was converted from heparin to long-term anticoagulation with warfarin achieving an INR level between 2 and 3.

It has been 2 years since the event, and the patient is doing well after the transition from warfarin to enoxaparin.

Discussion

This case of NART in a patient with univentricular heart disease who suffered a STEMI with echocardiographic evidence of regional wall motion abnormalities is not unique; however, because of the

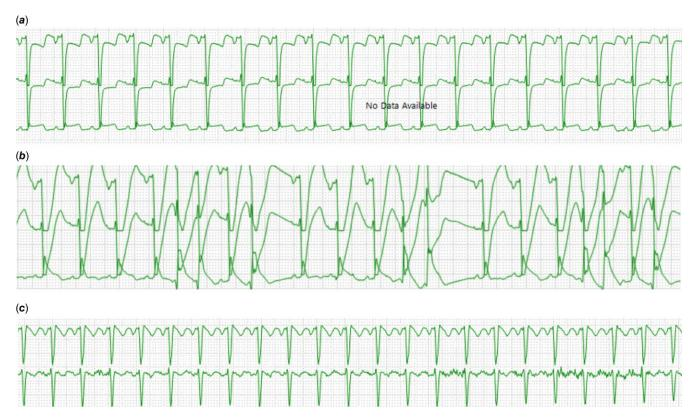

Figure 3. ST-segment changes (*a*) seconds before converting to a wide complex polymorphic ventricular tachycardia (*b*) and then organising back to a narrowed complex rhythm after morphine administration (*c*).

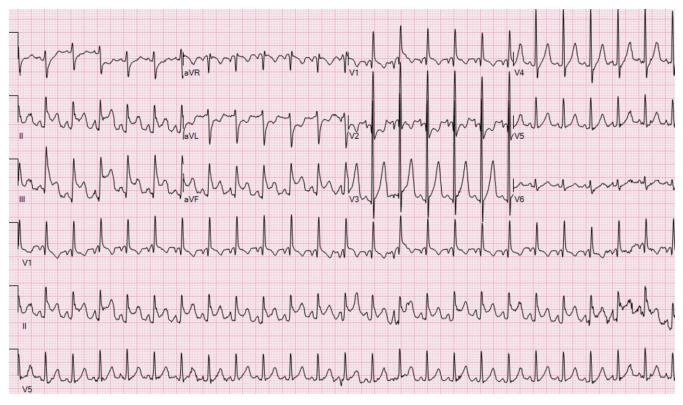

Figure 4. ST elevation in inferior leads and ST depression in I and aVL.

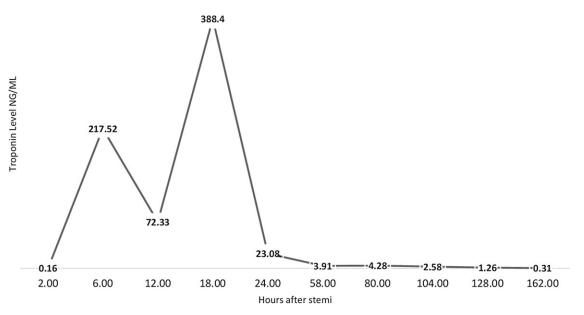

Figure 5. Troponin I level trends during the patient's hospitalisation. The ordinate depicts the troponin I level (ng/mL) and the abscissa depicts the time (hours) following the ST-segment elevation myocardial infarction (STEMI).

overall rarity of this phenomenon and the broad spectrum of clinical presentations and management strategies in this small subset of patients, we believe this case presentation is important to guide clinicians when facing a need to make prompt decisions in a high-risk situation.

With improved physiological, haematological, and biochemical monitoring of critically ill patients and increased awareness of thrombotic complications related to central venous lines, peripherally inserted central catheters, and ventricular assist devices, administration of systemic thrombolytics has gained more traction in dedicated cardiac ICUs. However, the decision to initiate this therapy requires multidisciplinary engagement with an in-depth discussion of the risks and benefits as they relate to each individual patient.

The patient we report represents a high-risk clinical scenario because of the single ventricle physiology, a complex surgical and catheterisation history that included multiple sternotomies, and difficult vascular access. Surgical or catheterisation-based intervention in this patient would have been challenging given the risk of embolisation. The level of complexity was heightened following the dislodgement of the NART and suspected distal coronary occlusion, given the lack of optimal catheter-based recanalisation options related to size. In view of these considerations and the time-sensitive need for myocardial reperfusion, we proceeded with systemic thrombolysis. Our approach was informed by other centres' clinical protocols as well as our own institutional experience and guidelines.³⁻⁵

STEMI is rare in paediatrics and usually associated with Kawasaki disease, nephrotic syndrome, and hypercholesterolaemia.^{6,5,7} NART in HLHS should be closely monitored in those with risk factors of haemodynamic changes, recent cardiotomy, aortic atresia or aortic stenosis with trivial antegrade flow, antegrade flow through native aorta competing with retrograde flow leading to stasis, length of native aortic root, and hypercoagulability.¹ Some children remain at risk of sudden cardiac death even after long-term anticoagulation treatment.² Family education regarding anticoagulation prior to discharge is vital for this vulnerable and complex group of patients. Given the risk of repeat NART, close follow-up is required.

Supplementary material. The supplementary material for this article can be found at https://doi.org/10.1017/S1047951124025150.

Financial support. None.

Competing interests. None.

Patient consent. Consent has been signed for submission of the case report to the journal.

References

- Rajab TK, Mitchell MB. Native aortic root thrombosis after norwood palliation for hypoplastic left heart syndrome. Ann Thorac Surg 2021; 112: 147–154.
- Owens ST, Gomez-Fifer C, Ensing GJ. Thrombus formation in the native aortic root in patients with hypoplastic left heart syndrome. Pediatr Cardiol 2006; 27: 385–387.
- 3. McCrindle BW, Rowley AH, Newburger JW, et al. Diagnosis, treatment, and long-term management of kawasaki disease: a scientific statement for health professionals from the American heart association. Circulation 2017; 135: e927–e99.
- Tarango C, Manco-Johnson MJ. Pediatric thrombolysis: a practical approach. Front Pediatr 2017; 5: 260.
- Burns JC, El-Said H, Tremoulet AH, Friedman K, Gordon JB, Newburger JW. Management of myocardial infarction in children with giant coronary artery aneurysms after kawasaki disease. J Pediatr 2020; 221: 230–234.
- Suryawanshi SP, Das B, Patnaik AN. Myocardial infarction in children: two interesting cases. Ann Pediatr Cardiol 2011; 4: 81–83.
- Charfeddine S, Yousfi C, Maalej B, Triki F, Abid L, Kammoun S. Acute myocardial infarction in a child with nephrotic syndrome. Rev Port Cardiol (Engl Ed) 2021; 40: 457.e1–57.e4.